

Maculopapular Rash with fever  
and arthralgia in Primary Care  
*Dr Feroz Khan , Specialist Family  
Medicine, Mediclinic Dubai.*

**Symptoms** :29/M -Fever on off 4  
weeks on & off  
-rash progressive maculopapular  
+Photosensitivity.  
-symmetrical pain of multiple  
joints tenderness/ inflammation  
-mild dyspnea at rest and perioral  
numbness.



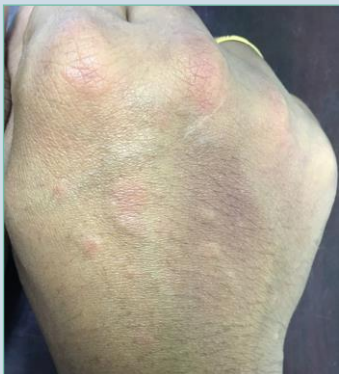

**Clinical  
Examination:**  
discoid shape  
maculopapular  
rash